

Immature Teratoma Associated With Anti-*N*-Methyl-D-Aspartate Receptor Encephalitis

Yuliya Malayev, DO, MPH; Jared Alberts, MD; Mary Ann Verardi, MD;
Anissa R. Mattison, DO; and Sherwin Imlay, MD

From the Departments of Internal Medicine (Drs Alberts and Verardi); Obstetrics and Gynecology (Dr Mattison); and Pathology (Dr Imlay) at St. Joseph Mercy Oakland Hospital in Pontiac, Michigan.

Financial Disclosures: None reported.

Support: None reported.

Address correspondence to Jared Alberts, MD, St. Joseph Mercy Oakland, 44405 Woodward Ave, Pontiac, MI 48341-5023.

E-mail:

jaredalberts@gmail.com

Submitted March 26, 2015;

revision received

May 3, 2015; accepted

June 8, 2015.

Gynecologic teratomas commonly present with pelvic symptoms. The authors report a case of teratoma causing acute psychosis, encephalopathy, and sudden-onset seizures in a previously healthy 33-year-old woman. After common organic causes were excluded, investigation revealed an immature teratoma containing brain tissue on her left ovary. Anti-*N*-methyl-D-aspartate receptor encephalitis was diagnosed and, with excision and medical management, her symptoms resolved and she was discharged home in stable condition. Encephalopathy is not commonly attributed to gynecologic causes, but anti-*N*-methyl-D-aspartate receptor encephalitis may be caused by ovarian teratomas with a neuronal component. Thorough gynecologic examination should be performed on any female patient presenting with new-onset psychosis, encephalopathy, and seizures, especially in the absence of other organic or structural causes. Thus, it is important to look at the whole patient and not just the symptoms.

J Am Osteopath Assoc. 2015;115(9):573-577

doi:10.7556/jaoa.2015.116

Ovarian teratomas typically present with pelvic symptoms; however, teratomas causing neuropsychiatric symptoms may occur if they contain brain tissue. *N*-methyl-D-aspartate (NMDA) receptor encephalitis usually occurs in young, otherwise healthy women.¹ Frequently, the diagnosis of NMDA receptor encephalitis is delayed because of the nature of the symptoms, with resulting delays in treatment and worse long-term neurologic outcomes. The present case emphasizes the importance of evaluating the whole patient in the presence of apparently localized symptoms and an unremarkable history.

Report of Case

A 33-year-old nulligravid woman started having musical hallucinations and generalized malaise, and 24 hours later she became disoriented and nonsensical. Her boyfriend brought her to the emergency department, where she grew paranoid and aggressive, requiring restraints. She was admitted to the hospital with a diagnosis of acute schizophrenia and given valproic acid, risperidone, haloperidol, and lorazepam before she was transferred to a psychiatric hospital.

The patient's medical, surgical, and obstetrical histories were unremarkable. Her menses were regular but with dysmenorrhea. According to her family, she did not have any psychiatric history but had a sister with bipolar disorder. She worked as a construction worker and lived with her significant other. She denied use of illicit substances, tobacco, or alcohol. She did not

take any prescription medications; however, a bottle of OxyElite (USPlabs LLC) diet pills was found at her house, and her family reported that she had taken weight loss medications in the past. Her family was unsure whether she had taken a diet pill before the onset of symptoms.

By the third day in the psychiatric facility, the patient's neurologic status worsened and generalized seizures developed. She was transferred to the community teaching hospital for further evaluation. Her examination results were unchanged, and a computed tomographic (CT) scan of the head did not reveal any abnormality. A neurologist evaluated the patient for these new-onset seizures and added levetiracetam to her regimen. Further encephalopathy workup with serum toxicity screening, blood alcohol level, thyroid stimulating hormone, and syphilis antibodies was performed along with an autoimmune workup, testing for levels of vitamins and herpes antibodies, and lumbar puncture. The aforementioned test results were all normal. The lumbar puncture specimen was clear, with 100% lymphocytosis, a white blood cell count of 13/mm, 0 monocytes, a protein level of 19 mg/dL, and a glucose level of 65 mg/dL.

Because of the lack of response to the standard treatments for patients with encephalitis and seizures, by hospital day (HD) 9, a diagnosis of anti-NMDA receptor encephalitis was suspected. A CT scan of the abdomen and pelvis was ordered because of the association of anti-NMDA receptor encephalitis with teratomas, and a serum antibody titer was concurrently sent to an outside laboratory to confirm the diagnosis. The CT scan showed a complex left ovarian mass measuring $9.2 \times 8.7 \times 10$ cm with differing densities (*Figure 1*). No ascites, omental caking, or other findings consistent with malignancy were noted. Gynecologic consult was requested, and the mass was confirmed on pelvic examination. Tumor marker levels were: α -fetoprotein, 25 ng/mL (reference range, <9 ng/mL); lactate dehydrogenase, 167 U/L (reference range, 100-200 U/L); CA-125, 35.6 U/mL (reference range, <35 U/mL); and β human chorionic gonadotropin, 0.6 mIU/mL (reference range, <2.9 mIU/mL).

The patient was given high-dose steroids on HD 13, with 1 g of solumedrol administered intravenously. Owing to deteriorating mental status on this day, a midline laparotomy with left salpingo-oophorectomy was performed. The mass was smooth, intact, and without excrescences. It contained cystic components as well as skin, hair, brain, bone, and cartilage (*Figure 2*). Staging was not performed because of the emergent nature of the case. The abdominal and pelvic regions showed no other pathologic findings. Endometriosis implants were noted but not excised. The final pathologic results confirmed the frozen section diagnosis of immature teratoma (*Figure 3*), and the antibody titers confirmed the suspicion of anti-NMDA receptor encephalitis.

After the solumedrol dose was completed, 0.4 mg/kg of intravenous immunoglobulin was started, but the course was discontinued because of mental status deterioration. She was given plasmapheresis through a Quinton catheter in the groin on HD 22, which improved her psychosis and agitation. Owing to swallowing difficulties, on HD 30 a percutaneous endoscopic gastrostomy tube was placed, and enteral feeding was initiated. By HD 41, she was transferred to inpatient rehabilitation and discharged 7 days later. She was scheduled to receive 3 courses of bleomycin-etoposide-platinum chemotherapy, and she continued to take anticonvulsant medication. If neuropsychiatric deterioration were to recur, she would have received second-line chemotherapy with cyclophosphamide and rituximab at 750 mg/m² monthly for 4 to 6 months and 375 mg/m² weekly for 4 weeks, respectively.

Discussion

Teratoma presenting with encephalitis is an uncommon but well-described condition in the psychiatric and medical literature. It was first reported in 1997¹⁻⁴ and formally defined in 2007 after the anti-NMDA receptor antibody was discovered.⁶ At least 500 cases have been reported,^{1,2} affecting both sexes but predominantly females (80%), with ages ranging from infancy to the 90s.^{2,7,8} Most

patients with a diagnosis of anti-NMDA receptor encephalitis are aged between 18.5 and 24 years,^{2,9-11} with associated teratoma in 60% of those who are female.^{9,12}

Symptoms start with a nonspecific prodrome, such as mucocutaneous blisters,⁷ headache, or fatigue. Patients are afebrile² and present within weeks with neuropsychiatric symptoms. Roughly 77% are initially evaluated by psychiatrists⁹ and receive diagnoses of bipolar disorder or schizophrenia.^{2,13} Symptoms include hallucinations, psychosis, memory disturbances, disinhibition, dyskinesia, autonomic dysfunction with flushing, tachycardia, arrhythmia, hypersalivation, catatonia, central hypoventilation, and diaphoresis.^{1,11,12}

The outcome depends on the speed of diagnosis, time to operation, and nosocomial complications.⁸ Excision of a teratoma yields improvement in 80% of patients.¹ Permanent neurologic sequelae remain in 11.5%,¹¹ and the mortality rate has been reported to be as high as 7%,¹ which is independent of teratoma type.¹¹

Teratomas with anti-NMDA receptors are related to immune infiltrates in the brain¹⁴; antibody deposits have been found in the brain on autopsy.¹⁵ The disease typically shows lymphocytic pleocytosis on cerebrospinal fluid (CSF) evaluation¹⁴ early in the disease and oligoclonal bands in advanced stages.¹⁶ Neuronal components in a teratoma typically trigger the immunologic reaction,¹⁵ although not all teratomas have neuronal components.¹⁷ The disease may be diagnosed by antibody titers, which are highest with confirmed malignancy¹⁰ and can be tested in blood, CSF, or tumor specimens. Normal antibody titers have a level less than 1:10 in the serum and less than 1:1 in the CSF.⁴ Levels should be monitored for improvement.

Symptom duration ranges from weeks to years, usually with rapid onset. Primary management involves tumor excision, high-dose steroids, intravenous immunoglobulins, or plasmapheresis.² Tumor excision is linked to recovery time. If the aforementioned treatment methods fail, second-line therapy with rituximab and cyclophosphamide can be administered.² Neurologic recovery is reported to be 80% by a median of 24 months, and typically after lengthy

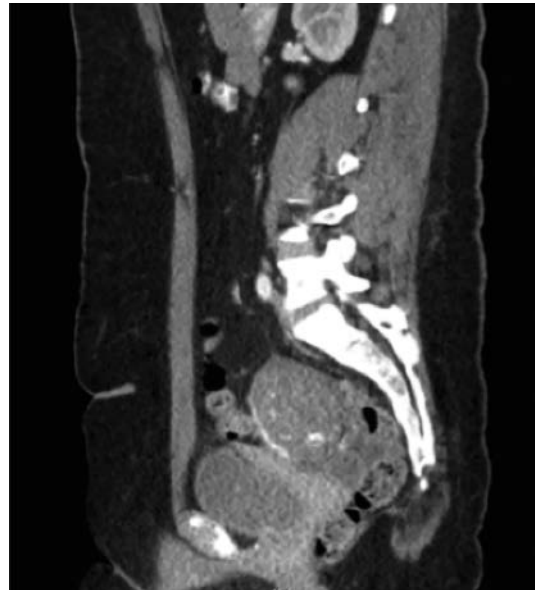

Figure 1. Computed tomographic scan showed left ovarian mass measuring 9.2 × 8.7 × 10 cm with differing densities.

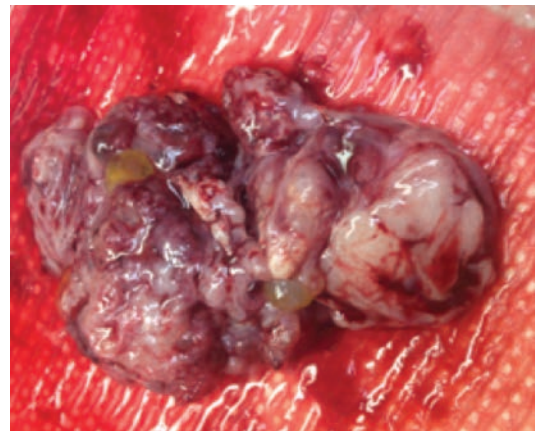

Figure 2. Gross image of immature ovarian teratoma. The smooth, intact mass contained cystic components as well as brain, bone, cartilage, hair, and skin.

hospitalization and multidisciplinary treatment approaches.¹ Relapse is possible in 12% of patients.¹ The differential diagnoses for anti-NMDA receptor encephalitis includes drug toxicity, metabolic dysfunction, psychosis, seizures, viral encephalitis, autoimmune encephalitis, neuroleptic malignant syndrome, vasculitic diseases, Hashimoto encephalopathy, other infection, or a space-occupying brain lesion.^{2,12}

Emergent surgical intervention is recommended after neurologic stabilization, with best outcomes when

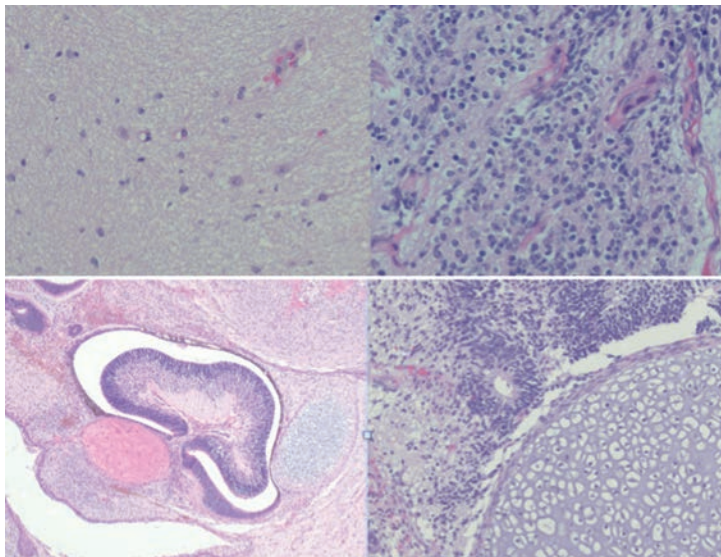

Figure 3.
Pathologic results confirmed diagnosis of immature teratoma.

performed less than 4 months after diagnosis.⁶ In a systematic review of cases, median time to surgical procedure for a teratoma was reported to be 28 days, with a range of 2 to 455 days (mean [SD], 71.4 [88.5] days), because the relationship between teratoma and encephalitis had been initially unclear in certain cases.¹¹ The typical surgical procedure was excision of teratoma with a cystectomy and unilateral salpingo-oophorectomy or debulking. Staging procedures were reserved for immature teratomas.¹¹ Outcomes are typically better for patients with shorter time to resection.⁶ It should be noted that owing to anesthetic drug interactions, anesthesia consultation is recommended to avoid undue stimulation of the glutamate receptors.

Eighty-eight percent of women with mature teratomas were reported to have a full recovery within months to 2 years, and 76% of women with immature teratomas had similar outcomes.¹¹ Isolated cases reported improvement without excision. This systematic review revealed that the mean (SD) time to hospital discharge and acceptable function was 3.6 (3.3) months, ranging from 2 weeks to 2 years.¹¹ Even without a diagnosed teratoma, laparoscopic evaluation is recommended with refractory disease.¹¹

Management of the current case included rapid development of a differential diagnosis and concurrent anti-NMDA receptor antibody testing, pelvic structure evaluation, and first-line treatment initiation. This process could have been expedited if a pelvic examination had been performed on admission, although nothing in the reported history suggested a pelvic pathologic condition. Further investigation into OxyElite found that the diet pills had been recalled because of reports of nonviral hepatitis and 1 death,¹⁸ but no reported associations with encephalitis were noted.

The operation performed 3 days after the teratoma diagnosis was one of the earliest reported excisions, which we believe contributed to the patient's recovery. Tumor markers had been tested to rule out other pelvic pathologic condition; endometriosis may have contributed to CA-125 elevation, as well as any of the components in the mass. Because of the emergent surgical procedure, surgical staging was not performed.

Postoperative management was complicated by inadequate analgesia; the patient required sedation with a fentanyl drip. A Foley catheter was maintained for a total of 20 days postoperatively for sedation, infection prevention during plasmapheresis, and prevention of further skin breakdown and fungal infection. She did develop 2 urinary tract infections, which were managed with ceftriaxone sodium.

The patient's nutritional status was suboptimal; she had received nothing by mouth because of seizures preoperatively, and intermittently tolerated oral intake after sedation was discontinued. Enteral tube feedings were suggested, but the patient was too agitated. Total parenteral nutrition was contraindicated owing to the plasmapheresis. Multiple swallow studies were performed; however, the results were inconsistent because of the patient's variable levels of alertness. She lost 10 kg during hospitalization.

Immature teratomas require full staging, but the patient's family was amenable to incomplete staging with the possibility of reoperation or chemotherapy.

They understood the recurrence risks and were reassured that the patient's childbearing potential would not be affected by the unilateral salpingo-oophorectomy. All appropriate follow-up appointments were scheduled for the patient upon discharge.

Conclusion

In a young female patient with acute encephalopathy or psychosis, it is important for physicians to evaluate for any organic causes of mental status changes, including gynecologic causes. Not all young women with encephalopathy will have an associated teratoma, but it is an important differential diagnosis to consider.

Acknowledgement

We thank Swati Malhar, MS IV, for assistance in data collection and her contribution to this paper.

References

1. Titulaer MJ, McCracken L, Gabilondo I, et al. Treatment and prognostic factors for long-term outcome in patients with anti-NMDA receptor encephalitis: an observational cohort study. *Lancet Neurol*. 2013;12(2):157-165. doi:10.1016/S1474-4422(12)70310-1.
2. Mann AP, Grevenuciova E, Lukas RV. Anti-N-methyl-D-aspartate-receptor encephalitis: diagnosis, optimal management, and challenges. *Ther Clin Risk Manag*. 2010;10:517-525. doi:10.2147/TCRM.S61967.
3. Vitaliani R, Mason W, Ances B, Zwerdling T, Jiang Z, Dalmau J. Paraneoplastic encephalitis, psychiatric symptoms, and hypoventilation in ovarian teratoma. *Ann Neurol*. 2005;58(4):594-604.
4. Azizyan A, Albrektson JR, Maya MM, Pressman BD, Moser F. Anti NMDA encephalitis: an uncommon autoimmune mediated form of encephalitis. *J Radiol Case Rep*. 2014;8(8):1-6. doi:10.3941/jrcr.v8i8.1566.
5. Nokura K, Yamamoto H, Okawara Y, Koga H, Osawa H, Sakai K. Reversible limbic encephalitis caused by ovarian teratoma. *Acta Neurol Scand*. 1997;95(6):367-363.
6. Dalmau J, Tuzun E, Wu HY, et al. Paraneoplastic anti-N-methyl-D-aspartate receptor encephalitis associated with ovarian teratoma. *Ann Neurol*. 2007;61(1):25-36.
7. Mann A, Machado NM, Liu N, Mazin AH, Silver K, Afzal KI. A multidisciplinary approach to the treatment of the anti-NMDA-receptor antibody encephalitis: a case and review of the literature. *J Neuropsychiatry Clin Neurosci*. 2012;24(2):247-254. doi:10.1176/appi.neuropsych.11070151.
8. Day GS, High SM, Cot B, Tang-Wai DF. Anti-NMDA-receptor encephalitis: case report and literature review of an under-recognized condition. *J Gen Intern Med*. 2011;26(7):811-816. doi:10.1007/s11606-011-1641-9.
9. Gable MS, Gaval S, Radner A, et al. Anti-NMDA receptor encephalitis: report of ten cases and comparison with viral encephalitis. *Eur J Clin Microbiol Infect Dis*. 2009;28:1421-1429. doi:10.1007/s10096-009-0799-0.
10. Dalmau J, Gleichman AJ, Hughes EG, et al. Anti NMDA receptor encephalitis: case series and analysis of the effects of antibodies. *Lancet Neurol*. 2008;7(12):1091-1098. doi:10.1016/S1474-4422(08)70224-2.
11. Ación P, Ación M, Ruiz-Maciá E, Martín-Estefanía C. Ovarian teratoma-associated anti-NMDAR encephalitis: a systematic review of reported cases. *Orphanet J Rare Dis*. 2014;9:157. doi:10.1186/s13023-014-0157-x.
12. Sabin TD, Jednacz JA, Staats PN. Case records of the Massachusetts General Hospital. Case 26-2008: a 26-year-old woman with headache and behavioral changes. *N Engl J Med*. 2008;359(8):842-853. doi:10.1056/NEJMcp0804644.
13. Steiner J, Walter M, Glanz W, et al. Increased prevalence of diverse N-methyl-D-aspartate glutamate receptor antibodies in patients with an initial diagnosis of schizophrenia: specific relevance of IgG NR1a antibodies for distinction from N-methyl-D-aspartate glutamate receptor encephalitis. *JAMA Psychiatry*. 2013;70(3):271-278. doi:10.1001/2013.jamapsychiatry.86.
14. Camdessanche JP, Streichenberger N, Cavillon G, et al. Brain immunohistopathological study in a patient with anti-NMDAR encephalitis. *Eur J Neurol*. 2011;18(6):929-931. doi:10.1111/j.1468-1331.2010.03180.x.
15. Tuzun E, Zhou L, Baehring JM, Bannykh S, Rosenfeld MR, Dalmau J. Evidence for antibody-mediated pathogenesis in anti-NMDAR encephalitis associated with ovarian teratoma. *Acta Neuropathol*. 2009;118(6):737-743. doi:10.1007/s00401-009-0582-4.
16. Irani SR, Bera K, Waters P, et al. N-methyl-D-aspartate antibody encephalitis: temporal progression of clinical and paraclinical observations in a predominantly non-paraneoplastic disorder of both sexes. *Brain*. 2010;133(pt 6):1655-1667. doi:10.1093/brain/awq113.
17. Naoura I, Didelot A, Walker F, Luton D, Koskas M. Anti-N-methyl-D-aspartate receptor encephalitis complicating ovarian teratomas: a case report. *Am J Obstet Gynecol*. 2011;205(4):e6-e8.
18. Food and Drug Administration. OxyElite Pro Supplements Recalled. <http://www.fda.gov/ForConsumers/ConsumerUpdates/ucm374742.htm>. Accessed July 16, 2015.

© 2015 American Osteopathic Association