

## Appendicitis in Children and Young Adults: Is CT Overused?

### ALSO IN THIS ISSUE

#### Editorials:

Realigning the *JAOA*

"Image Gently" in Youths

OMM for Patients With Carpal Tunnel Syndrome

Elevated Factor VIII in Cerebral Venous Thrombosis

Clinical Images: Massive Gastrointestinal Hemorrhage

Letters

Book Reviews



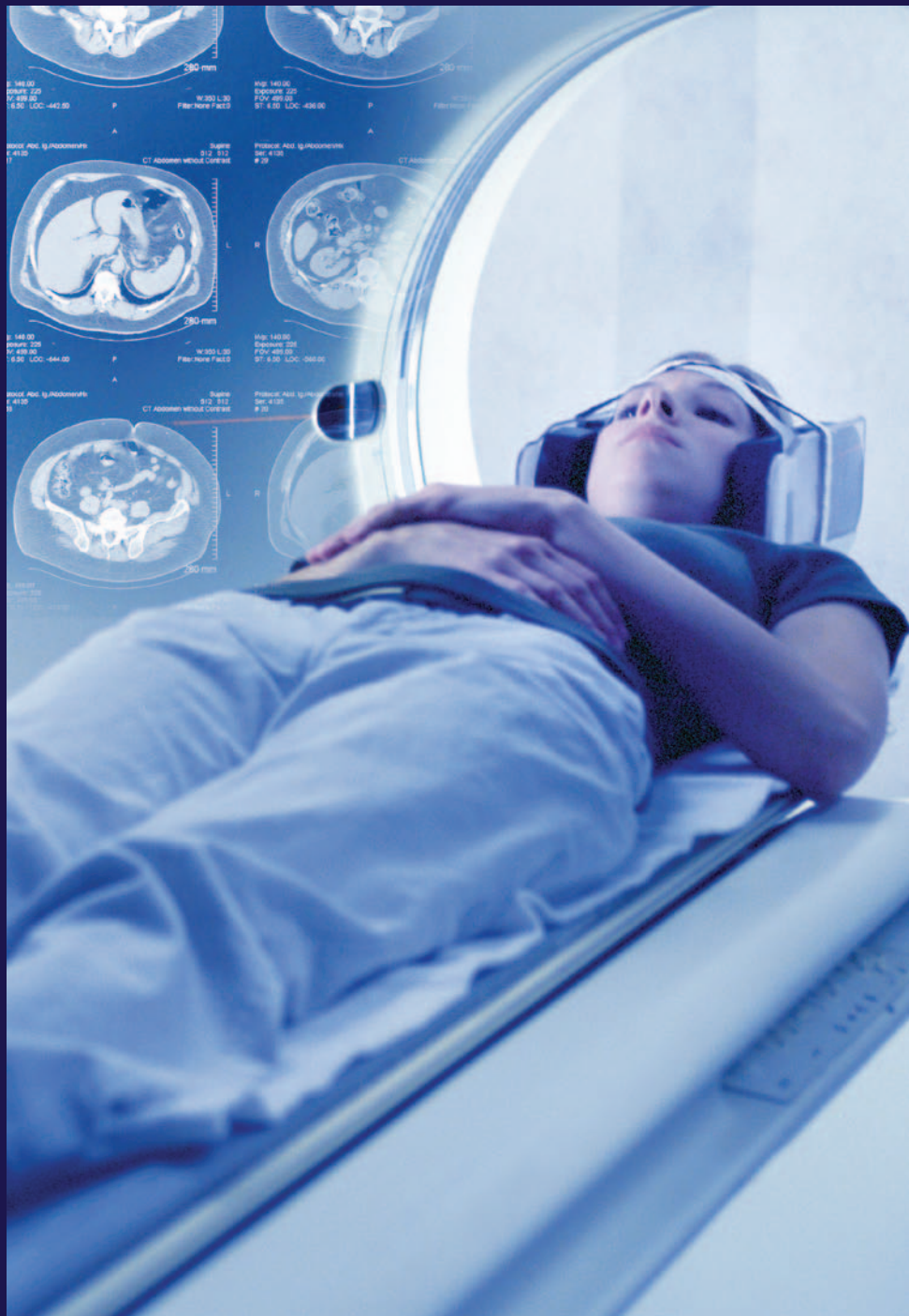

JAOA March 2012 112(3):105-148  
Appendicitis/Realigning the *JAOA*/Imaging in Youths/Carpal Tunnel Syndrome/Cerebral Venous Thrombosis